| Student:<br>Date:                                |   | Names of  | Lab Partners:  |   |                              |                                       |            |
|--|---|---|--|---|------------------------------|---------------------------------------|------------|
| [Final score o                                   | ut of   | points:   | ]  |   |                              |                                       |            |
| get a 3-dimen                                    | u will be<br>sional pi  | cture of how  | nany characteristics<br>the systems of a b<br>tory, digestive and                                  | ody work                                    | together. Nov                | w you'll have the                     | 9          |
| The Classificat                                  | tion of th  | e Rat ( <i>Rattu</i> s  | s norvegicus):   |   |                              |                                       |            |
|  | es not m  | ean "to cut u   | hordata<br><b>bphylum</b> : Vertebra<br><b>Class</b> : Mamm<br><b>Orde</b><br>up." Rather, it mean | nalia<br>er: Rodent<br>Family<br>ns "to exp | r: Muridae Genus: Ratto Spec | cies: Norvegicus<br>ng." Therefore, p | lease      |
| absolutely ned                                   | cessary t<br>lies unde  | o expose an e<br>erneath. Appi  | this lab for proper organ. Raise struct roach the dissection                                       | ures that                                   | you wish to cu               | ut with forceps s                     | o that you |
|  | rved anii<br>cting pan  |   |  | •   | Forceps<br>Probe<br>Pins     |                                       |            |
| Part One: Ex                                     | ternal A  | natomy  |  |   |                              |                                       |            |
| divided into si  Crania Cervid Pecto Thora Abdor | x anator<br>al region<br>cal regior<br>ral regio<br>cic regio<br>men – be | nical regions:<br>– head<br>n – neck<br>n – area whe<br>n – chest are | ere front legs attach  | า   | terms are und                | lerlined. The rat'                    | s body is  |

- 2. Note the hairy coat that covers the rat and the sensory hairs (whiskers) located on the rat's face, called <u>vibrissae</u>.
- 3. The mouth has a large cleft in the upper lip which exposes large front <u>incisors</u>. Rats are gnawing mammals, and these incisors will continue to grow for as long as the rat lives.

- 4. Note the eyes with the large <u>pupil</u> and the <u>nictitating membrane</u> found at the inside corner of the eye. This membrane can be drawn across the eye for protection. The <u>eyelids</u> are similar to those found in humans.
- 5. The ears are composed of the external part, called the pinna, and the auditory meatus, the ear canal.
- 6. Locate the <u>teats</u> on the ventral surface of the rat. Check a rat of another sex and determine whether both sexes have teats.
- 7. Examine the tail. The tails of rats do not have hair. Other rodents, like gerbils, do.
- 8. Locate the <u>anus</u>, which is ventral to the base of the tail.
- 9. Determine whether your rat is male or female by looking near the tail for the male or female genital organs.

| _     |      |         |     |
|-------|------|---------|-----|
| Teac  | hor  | Initial | c·  |
| ııcac | 1161 | ııııcıa | 13. |

#### Part Two: Respiratory System

The respiratory is responsible for the exchange of gases. The rat must take in oxygen for respiration processes and must rid itself of carbon dioxide waste.

- 1. You will carefully remove the skin and abdominal/thoracic muscles of the rat to expose the organs beneath. Use scissors to cut through the abdominal wall of the rat following the incision marks as shown in Figure 1.
- 2. Cut slowly and carefully; do not cut too deeply too prevent damaging the underlying structures. Keep the tip of your dissection tool pointed upwards. Note: when you cut through the thoracic cavity, you will encounter bone; cut through this carefully. Once the incisions have been made, pin all skin flaps to the side of the rat to better visualize the internal organs.
- 3. Locate the <u>trachea</u>. The trachea is a tube that extends from the neck to the chest. It is white and lined with cartilage. The opening of the trachea is the <u>glottis</u>. The enlargement at the anterior end of the trachea is the <u>larynx</u> (voice box) which contains the vocal chords.
- 4. The trachea splits in the chest cavity into two <u>bronchi</u>. Each of these air tubes extends into the lungs and splits into smaller tubes called <u>bronchioles</u>. Using this information, locate the two <u>lungs</u> which lie on either side of the heart.
- 5. Locate the thin muscular <u>diaphragm</u> just above the liver. This muscle is responsible for drawing air into the chest cavity.

[Teacher Initials: \_\_\_\_]

#### **Part Three: Digestive System**

- 1. Locate the large, reddish-brown organ called the <u>liver</u> which occupies much of the abdominal space. It is just under the diaphragm. The liver has many functions, one of which is to produce bile which aids in the digestion of fats. The liver also stores glycogen and transforms wastes into less harmful substances. Rats do not have a gall bladder (which is used for bile storing in other animals).
- 2. Locate the <u>esophagus</u> which runs through the diaphragm and moves food from the mouth to the stomach. It is distinguished from the trachea by its lack of cartilage rings.
- 3. Locate the <u>stomach</u> on the right side just under the liver. The function of the stomach includes food storage, physical breakdown of food, and the digestion of protein. The opening between the esophagus and the stomach is called the cardiac sphincter. The outer margin of the curved stomach is called the greater curvature; the inner margin is called the lesser curvature.
- 4. Locate the <u>spleen</u> which is about the same colour as the liver and is attached to the greater curvature of the stomach. It is shaped like a banana and is associated with the circulatory system and functions in the destruction of blood cells and blood storage. It helps with the function of the immune system. A person may live without a spleen but are more likely to get sick.
- 5. Locate the <u>pancreas</u> which is a thin membrane that may be white and granular. It lies beneath the stomach. The pancreas produces digestive enzymes that are sent to the intestine via the pancreatic duct.
- 6. Locate the <u>small intestine</u> which is a slender coiled tube that receives partially digested food from the stomach via the pyloric sphincter. The term "small" refers to its diameter, not its length. It consists of three sections: duodenum, ileum, and jejunum. Observe that the small intestine is not loose in the abdominal cavity but is held in place by the <u>mesentery</u>. Check and look for veins and arteries in the clear mesentery; they transport nutrients.
- 7. Locate the <u>cecum</u> which is a pouch that connected between the large and small intestine. Food is temporarily stored in the cecum while helpful bacteria digest the cellulose found in plant cells. Most herbivores have a large cecum. In humans and other omnivores, the cecum is smaller and referred to as the appendix.
- 8. Locate the <u>large intestine</u> which is the large, possibly greenish tube that extends from the small intestine and leads to the <u>anus</u>. The final stage of digestion and water absorption occurs in the <u>colon</u> and contains a variety of bacteria to aid in digestion.

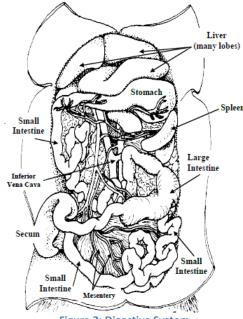

**Figure 2: Digestive System** 

9. Locate the <u>rectum</u> which is the short, terminal section of the colon between the descending colon and anus. The rectum temporarily stores feces before they are expelled from the body.

[Teacher Initials: \_\_\_\_]

#### **Part Four: Circulatory System**

The general structure of the circulatory system of the rat is almost identical to that of humans. Pulmonary circulation carries blood through the lungs for oxygenation and then back to the heart. Systematic circulation moves oxygenated blood through the body after it has left the heart

1. Observe the interior of the rat for any veins and arteries. <u>Veins</u> carry used blood (blue) back to the heart and lungs. <u>Arteries</u> carry oxygenated blood to the muscles and organs that need it. The arteries in your rat should be stained red for easy identification. Use Figures 3 and 4 to help you locate the major veins and arteries.

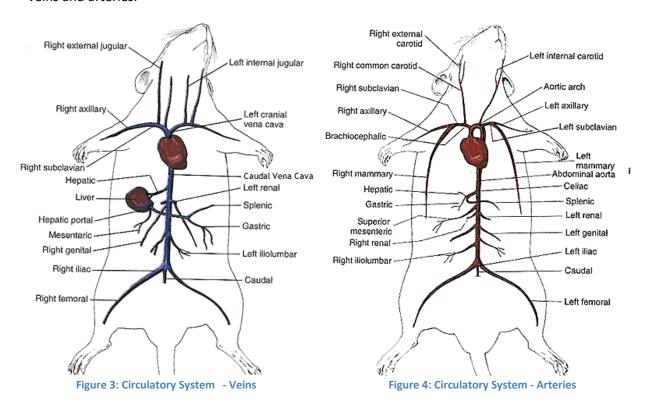

- 2. Locate the heart which is covered in a thin, tough membrane called the pericardium.
- 3. **Proceed slowly and cautiously** with this next step. Remove the heart from the pericardial sac. You will need to sever the arteries and veins connecting the heart to the circulatory system. Leave as many of the veins and arteries attached to the heart as possible.
- 4. Identify the <u>aorta</u>, the <u>superior vena cava</u> and <u>pulmonary artery</u>.
- 5. Cut the heart in half through the frontal plane using a sharp blade. The heart is composed of four chambers. Use Figure 5 to help you locate the 2 <u>atria</u> and 2 <u>ventricles</u>. You may also notice the septum. It is the structure that separates the two ventricles.

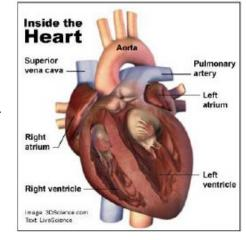

[Teacher Initials: \_\_\_\_]

### **Part Five: Urogenital System**

Figure 5: Cross Section of a Heart

This section is a study of the urogenital system. "Uro" stand for the urinary system; "genital" stands for the reproductive system. The urinary/excretory system and genital system are structurally related.

- 1. Locate the <u>kidneys</u> which are the primary organs of the excretory system. These organs are large bean shaped structures located towards the back of the abdominal cavity on either side of the spine.
- 2. Remove one of the kidneys and cut it lengthwise. Notice the very fine veins and arteries within. Locate the <u>cortex</u> and <u>medulla</u> on one half of the kidneys.
- 3. Locate the <u>adrenal glands</u> which are the small yellow glands embedded in the fat on top of the kidneys. They secrete adrenaline into the blood during times of stress (ie. fight or flight)

#### 4. For male rats:

- a) The major reproductive organs of the male rat are the testes (singular: testis) which are located in the scrotal sac. Cut through the sac carefully to reveal the testis. On the surface of the testis is a coiled tube called the epididymis which collects and stores sperm cells. The tubular vas deferens moves sperm from the epididymis to the urethra, which carries sperm through the penis and out the body.
- b) The lumpy brown glands located to the left and right of the urinary bladder are the <u>seminal vesicles</u>. The gland below the bladder is the <u>prostate gland</u> and it is partially wrapped around the penis. The seminal vesicles and the prostate gland secrete materials that form the seminal fluid (semen).

#### For female rats:

- a) The short gray tube lying dorsal to the urinary bladder is the <u>vagina</u>. The vagina divides into two <u>uterine horns</u> that extend toward the kidneys. This duplex uterus is common in some animals and will accommodate multiple embryos (a litter). In contrast, a uterus found in humans has a single chamber for the development of a single embryo.
- b) At the tops of the uterine horns are small lumpy glands called <u>ovaries</u>, which are connected to the uterine horns via <u>oviducts</u>. The oviducts are extremely tiny and may be difficult to find without a dissecting scope.

#### [Teacher Initials: \_\_\_\_\_

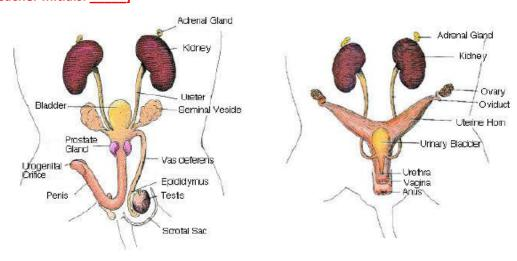

Figure 6: Male Rat (left) and Female Rat (right) Reproductive Organs

#### **Part Six: Additional Observations**

Before moving on to part seven, please read the accompanying worksheet and lab-write up directions. You may have to make additional observations so that you are able to write your lab report.

#### Part Seven: Clean-up

- 1. With soap, wash all the utensils you used except for the scalpel. The instructor will collect all blades at the end of the dissection.
- 2. Wash and thoroughly rinse the dissecting pan.
- 3. Dispose of the rat according to your instructor's directions.
- 4. Return all materials to their appropriate bin.
- 5. Clear and wipe down your workspace.

### **Part Eight: Final Notes**

- You must complete the ticket out the door by the end of this lab.
- You have a lab report to complete for this dissection.

# PRE-LAB

In this lab you will have to find and identify the structures from the following systems in a rat. Write a brief description of the structure and the function that it has.

| Digestive Sys | stem     |
|---------------|----------|
| Liver         |          |
| Stomach       |          |
| Intestines    |          |
| Colon         |          |
| Esophagus     |          |
| Pancreas      |          |
| Cecum         |          |
| Circulatory S | ystem    |
| Diaphragm     |          |
| Heart         |          |
| Lungs         |          |
| Trachea       |          |
| General Tern  | ninology |
| Anterior      |          |
| Posterior     |          |
| Ventral       |          |
| Dorsal        |          |

# **DISSECTION CHECKLIST**

These are the structures that you are expected to identify. Ask the teacher to check each box as you identify the corresponding organ/structure and orally explain the function of each organ.

| Respir  | atory System                              |                      |
|---------|---|----------------------|
|         | Trachea                                   | Diaphragm            |
|         | Lungs                                     | Bronchi              |
| Digest  | ive System                                |                      |
|         | Liver                                     | Large Intestine      |
|         | Esophagus                                 | Rectum               |
|         | Stomach                                   | Spleen               |
|         | Pancreas                                  | Cecum                |
|         | Small Intestine                           |                      |
| Circula | atory System                              |                      |
|         | Heart                                     | Aorta/Aortic Arch    |
|         | Superior Vena Cava                        | Right/left Atrium    |
|         | Pulmonary Artery                          | Right/left Ventricle |
| Excret  | ory/Reproductive System                   |                      |
|         | Kidneys                                   |                      |
|         | Adrenal Glands                            |                      |
|         | Ovaries (female only)                     |                      |
|         | Testes (male only)                        |                      |
| Check   | all that apply:                           |                      |
|         | I have disposed of the rat appropriately. |                      |
|         | My lab bench has been wiped and cleaned.  |                      |